



2022 NATIONAL FFA HORSE EVALUATION

TEAM PRACTICAL ACTIVITY #3

Equine Anatomy — Hoof Parts (10 points per question) 50 points

As a team, review the following questions; you will have 10 minutes for this activity. One team member should mark each answer on the team E-scan sheet.

1. What is the appropriate term used for the part of the hoof in the illustration below?



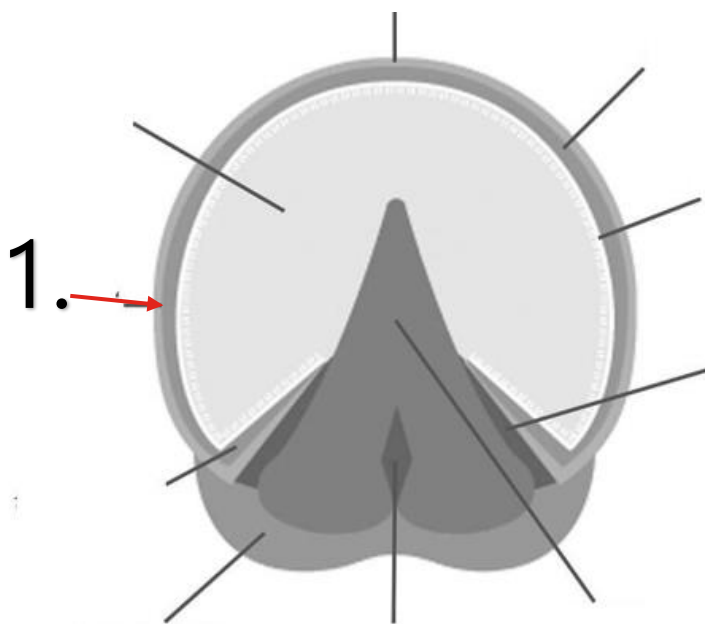

- A. White Line
- B. Epidermal Laminae
- C. Stratum Medium
- D. Wall
- E. Sole

2. What is the appropriate term used for the part of the hoof in the illustration below?



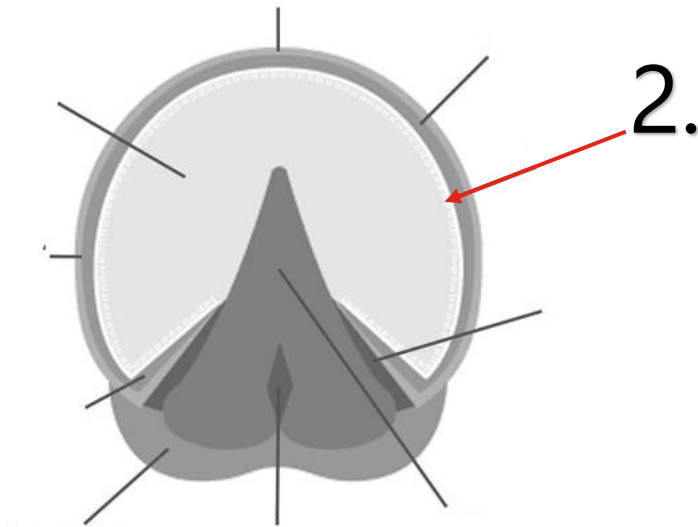

- A. White Line
- B. Epidermal Laminae
- C. Stratum Medium
- D. Wall
- E. Sole

3. What is the appropriate term used for the part of the hoof in the illustration below?



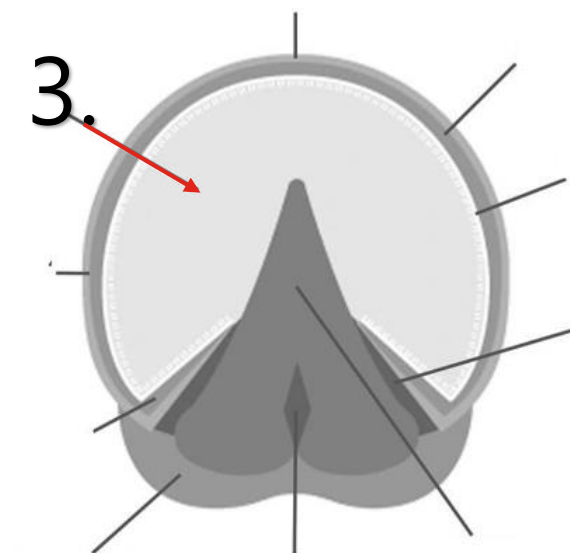

- A. White Line
- B. Epidermal Laminae
- C. Stratum Medium
- D. Wall
- E. Sole

4. What is the appropriate term used for the part of the hoof in the illustration below?



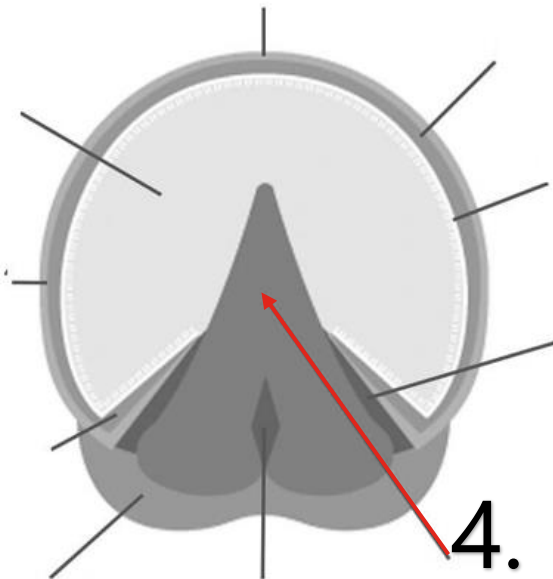

- A. Collateral Groove
- B. Central Sulcus
- C. Frog
- D. Heel Bulb
- E. Wall

5. What is the appropriate term used for the part of the hoof in the illustration below?



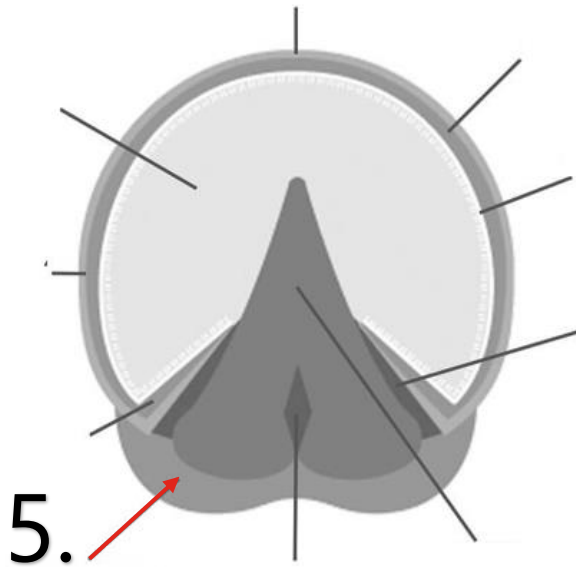

- A. Collateral Groove
- B. Central Sulcus
- C. Frog
- D. Heel Bulb
- E. Wall